

# Direct restorations with 3M™ Filtek™ One Bulk Fill Restorative on upper premolar and molar due to primary and secondary caries.

Clinical dentistry and photography by: Dr. Giuseppe Marchetti, Parma, Italy

## About the Case:

Female patient 35 years old.

The patient came to the dental office with caries in multiple teeth and pain.

## Challenge:

For direct restorations like these, it is critical to have excellent adaptation to ensure good marginal contact. Good handling and sculptability are important when shaping the material.

## Step-by-Step:



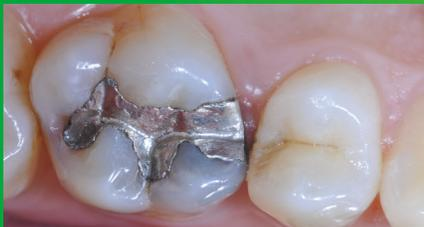

Fig. 1: Initial Situation: Replacement of an insufficient amalgam restoration of first upper molar and treatment of carious lesion on premolar. Patient was experiencing pain.



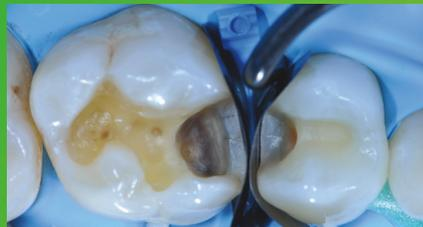

Fig. 2: Amalgam and carious tissue removed. Placement and adaptation of the sectional matrix.



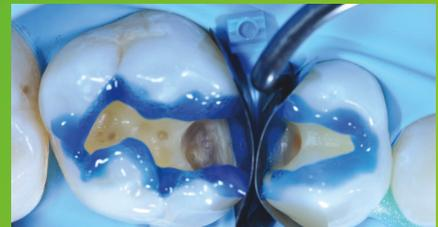

Fig. 3: Enamel is etched for 15 seconds using 3M™ Scotchbond™ Universal Etchant for a selective etch approach, followed by rinsing and lightly drying.



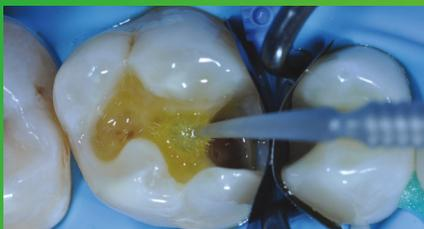

Fig. 4: 3M™ Scotchbond™ Universal Adhesive is applied and scrubbed into the surface for 20 seconds. After air drying for approximately 5 seconds, the adhesive is light cured for 10 seconds with 3M™ Elipar™ DeepCure-S LED Curing Light.

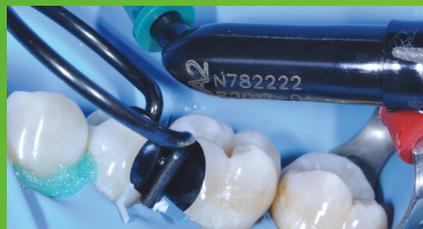

Fig. 5: 3M™ Filtek™ One Bulk Fill Restorative, in shade A2, is directly placed into the cavity in a single increment and then cured according to the Instructions for Use.



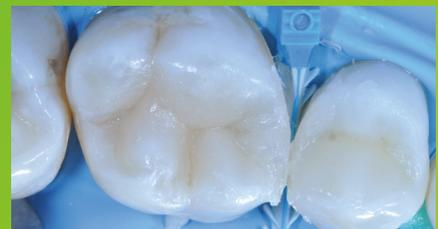

Fig. 6: 3M™ Filtek™ One Bulk Fill Restorative following contouring and finishing.

## Direct restorations with 3M™ Filtek™ One Bulk Fill Restorative on upper premolar and molar due to primary and secondary caries (continued)



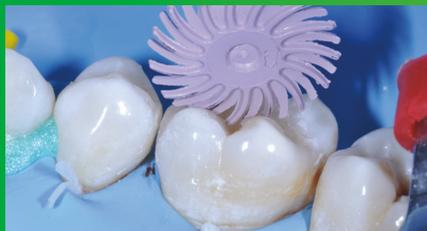

Fig. 7: After using the 3M™ Sof-Lex™ Pre-Polishing Spiral, a final high-gloss polish is created using the 3M™ Sof-Lex™ Diamond Polishing Spiral on a moist surface.



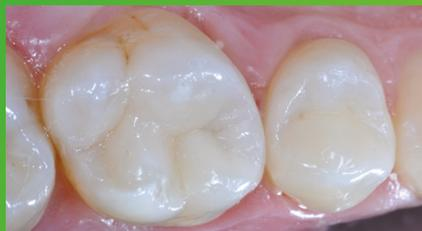

Fig. 8: Final restoration is very natural-looking and aesthetic.

### The 3M Difference:

For large posterior restorations, incremental layering can be timely and lead to poor marginal adaptation. With its easy handling and excellent adaptation, 3M™ Filtek™ One Bulk Fill Restorative enables one-step placement up to 5 mm. Additionally, its increased opacity results in more aesthetic posterior restorations.

Refer to Instructions for Use (IFU) for complete product information.



#### 3M Oral Care

3M Australia Pty Limited  
Building A, 1 Rivett Rd  
North Ryde NSW 2113  
Ph: 1300 363 454  
3M.com.au/oralcare

3M New Zealand Limited  
94 Apollo Drive, Rosedale  
Auckland 0632  
Ph: 0800 80 81 82  
3M.co.nz/oralcare

3M, Elipar, Filtek, Scotchbond and Sof-Lex are trademarks of 3M Company.  
All other trademarks are owned by other companies. Please recycle. © 3M 2017.  
All rights reserved.